

23136

(12) NACH DEM VERTRAG ÜBER DIE INTERNATIONALE ZUSAMMENARBEIT AUF DEM GEBIET DES
PATENTWESENS (PCT) VERÖFFENTLICHTE INTERNATIONALE ANMELDUNG

(19) Weltorganisation für geistiges Eigentum
Internationales Büro



(43) Internationales Veröffentlichungsdatum
11. Dezember 2003 (11.12.2003)

PCT

(10) Internationale Veröffentlichungsnummer
WO 03/102588 A2

(51) Internationale Patentklassifikation⁷: G01N 33/574,
C12Q 1/68, A61K 31/44

(21) Internationales Aktenzeichen: PCT/EP03/05710

(22) Internationales Anmeldedatum:
30. Mai 2003 (30.05.2003)

(25) Einreichungssprache: Deutsch

(26) Veröffentlichungssprache: Deutsch

(30) Angaben zur Priorität:
102 24 534.7 31. Mai 2002 (31.05.2002) DE

(71) Anmelder und

(72) Erfinder: DOLDERER, Jürgen [DE/DE]; Rheingaus-
trasse 136, 65375 Oestrich-Winkel (DE).

(74) Anwalt: MEYER-DULHEUER, Karl-Hermann; Met-
zlerstrasse 27, 60594 Frankfurt am Main (DE).

(81) Bestimmungsstaaten (national): AE, AG, AL, AM, AT,
AU, AZ, BA, BB, BG, BR, BY, BZ, CA, CH, CN, CO, CR,

CU, CZ, DE, DK, DM, DZ, EC, EE, ES, FI, GB, GD, GE,
GH, GM, HR, HU, ID, IL, IN, IS, JP, KE, KG, KP, KR,
KZ, LC, LK, LR, LS, LT, LU, LV, MA, MD, MG, MK,
MN, MW, MX, MZ, NO, NZ, OM, PH, PL, PT, RO, RU,
SD, SE, SG, SK, SL, TJ, TM, TN, TR, TT, TZ, UA, UG,
US, UZ, VN, YU, ZA, ZM, ZW.

(84) Bestimmungsstaaten (regional): ARIPO-Patent (GH,
GM, KE, LS, MW, MZ, SD, SL, SZ, TZ, UG, ZM, ZW),
eurasisches Patent (AM, AZ, BY, KG, KZ, MD, RU, TJ,
TM), europäisches Patent (AT, BE, BG, CH, CY, CZ, DE,
DK, EE, ES, FI, FR, GB, GR, HU, IE, IT, LU, MC, NL,
PT, RO, SE, SI, SK, TR), OAPI-Patent (BF, BJ, CF, CG,
CI, CM, GA, GN, GQ, GW, ML, MR, NE, SN, TD, TG).

Veröffentlicht:

— ohne internationalen Recherchenbericht und erneut zu ver-
öffentlichen nach Erhalt des Berichts

Zur Erklärung der Zweibuchstaben-Codes und der anderen Ab-
kürzungen wird auf die Erklärungen ("Guidance Notes on Co-
des and Abbreviations") am Anfang jeder regulären Ausgabe der
PCT-Gazette verwiesen.

WO 03/102588 A2

(54) Title: DIAGNOSTIC AGENT, METHOD FOR DETECTING A CARCINOMA, AND MEANS FOR THE TREATMENT THEREOF

(54) Bezeichnung: DIAGNOSTIKUM UND NACHWEISVERFAHREN FÜR EIN KARZINOM UND MITTEL ZU SEINER BE-
HANDLUNG

(57) Abstract: Disclosed are a diagnostic agent and a method for detecting a carcinoma, according to which at least one HERG
potassium channel is detected in a tissue sample of a human colon or rectum. Also disclosed is the use of the anti-arrhythmic agent
E-4031 for treating a colorectal carcinoma.

(57) Zusammenfassung: Es wird ein Diagnostikum und ein Nachweisverfahren eines Karzinoms beschrieben, bei dem in einer
Gewebeprobe des menschlichen Dickdarms oder Enddarms mindestens ein HERG-Kaliumkanal nachgewiesen wird. Ausserdem
wird die Verwendung des Antiarrhythmikums E-4031 zur Behandlung des colorektalen Karzinoms beschrieben.

**DIAGNOSTIC AGENT AND METHOD FOR DETECTION OF CANCER AND
A MEANS FOR TREATMENT OF SAME**

This invention relates to a diagnostic agent and a method for detection of cancer,
5 in particular a method for detection of colorectal cancer (cancer of the large
intestine) in a tissue biopsy of the human colon or rectum and a means for
treatment of carcinoma, in particular colorectal carcinoma.

10 Cancer is known to have become increasingly important in all countries. Treatment
of cancer and therapeutic success depend to a significant extent on prompt
detection of the cancer. Therefore, there is a great demand for reliable cancer
diagnostic agents, in particular those that allow detection of metastases and
micrometastases, even when there are no definite histological findings or when the
histological findings are negative.

15 Colorectal cancer is the second main cause of cancer fatalities; the incidence has
been increasing steadily and it often recurs after a curative surgical operation.
Colorectal cancer (malignant tumors of the colon and rectum) are occurring in a
constantly increasing incidence in industrial countries and constitute the second
20 most common type of cancer in men and the third most common in women.
Colorectal cancer constitutes 50% of malignancies. There are more than 200,000
new cases of colorectal cancer each year, and more than 100,000 patients die of
it. Colorectal cancer is thus the second leading cause of death due to cancer.

25 Colorectal cancer may develop *de novo* or as part of an adenoma-carcinoma
sequence in an adenomatous polyp. The probability of a malignancy is between
1% and 40% in the case of adenomas. To this extent, the patients with colorectal
polyps constitute a risk group.

30 For this reason, early detection of colorectal cancer in adenomas and reliable
differentiation from benign colorectal tissue are of crucial importance, especially for
the prognosis and course of treatment.

The diagnosis and prognosis for this type of cancer are influenced by a variety of properties which are present at the time of the initial diagnosis. These factors include age, sex, duration of symptoms, condition of the intestinal obstruction, tumor localization, the need for a blood transfusion and the quality of the surgical intervention. Although a number of tumor properties such as vascular lymphatic invasiveness, the degree of differentiation and the preoperative titer of conventional tumor markers have shown a prognostic relevance, but there are no suitable markers for detection of early stages of cancer (benign colorectal precursors (adenomas) that become malignant) or for histopathologically unremarkable micrometastases (minimal residual disease) which may be responsible for a recurrence of the carcinoma, even after curative surgical resection. The tumor markers CEA, CK 19 and CK 20 which have been used in the past are indicative of the current prognosis but are unreliable in a differential diagnosis.

Therefore, the object of this invention is to make available a reliable diagnostic agent and a method for detection of colorectal cancer and also to permit the use of an effective agent for treatment of colorectal cancer.

20

To achieve this object, this invention proposes that a tissue biopsy of the human colon or rectum should be tested for the presence of HERG potassium channels.

Therefore, the object of this invention is a diagnostic agent for detection of colorectal cancer with which it is possible to detect the presence of at least one HERG potassium channel in a tissue specimen of the human colon or rectum, which is free of HERG potassium channels in a healthy person, or in body fluids. Another object of the present invention is a method for diagnosing colorectal cancer, whereby the presence of at least one HERG potassium channel is detected in a tissue biopsy of the human colon or rectum, which is free of HERG potassium channels in a healthy person, or in lymph nodes or in a body fluid.

30

Detection of a HERG potassium channel with the diagnostic agent according to the present invention is of course a reliable indication of the presence of colorectal cancer only if the detection is performed in a tissue biopsy of the human colon or rectum or in lymph nodes or in a body fluid which is free of HERG potassium channels in a healthy person. This is not true of myocardial tissue or the brain, where HERG potassium channels always occur in a healthy person. However, if a HERG potassium channel is detected in a tissue biopsy of the colon or rectum, for example, which are known to never have HERG potassium channels under normal conditions, then this is a reliable detection of the presence of cancer.

Detection of cancer based on the occurrence of HERG potassium channels is reliable even if this detection is performed in a body fluid such as blood, blood plasma, blood serum, urine, perspiration or lacrimal fluid or even feces in which HERG potassium channels never occur under normal conditions.

An example of the inventive method and diagnosing a cancer consists of diagnosing a colorectal cancer by detecting at least one HERG potassium channel in a tissue biopsy of the human colon.

For the diagnosis, a tissue biopsy of the colon and/or rectum is examined in the laboratory; the HERG potassium channel is expressed in colorectal carcinoma cells and can be detected by the highly sensitive RT-PCR method as well as by the immunohistochemical tests that are widely used in clinical practice. The surprising and valuable finding is that the HERG potassium channel is a highly selective functional tumor marker for colorectal carcinoma and thus can be used in diagnostics, especially for detection of early stages of cancer, for detection of unremarkable micrometastases and for differentiation from healthy colorectal tissue.

Members of the ether a-go-go (EAG) potassium channel family, in particular the eag-dependent gene product (eag-related gene; ERG) such as the human ERG (HERG) potassium channel are suitable for diagnostic purposes. They can be

found in various tumor cell lines of varying histogenesis; it is known that they play a role in cell proliferation and transformation.

5 The reverse transcriptase polymerase chain reaction (RT-PCR) is a very efficient and highly sensitive method of detecting minimal tumor-associated mRNA transcription. Immunohistochemistry is a customary and widespread method in clinical practice and is therefore easy to integrate into routine techniques.

10 The HERG potassium channel (HERG = human eag-related gene) is a special type of human potassium channel which belongs to the eag (ether a-go-go) family of voltage-activated potassium channels. The HERG potassium channel evidently plays an important pathophysiological role in the regulatory mechanisms in neoplastic cells of varying histopathogenesis and triggers unlimited tumor growth.

15 The present invention proposes the use of the antiarrhythmic agent E-4031 for treatment of colorectal carcinoma cells. This is based on the valuable finding that the functional HERG potassium channel that plays an important role in cell proliferation and in carcinoma growth can be blocked selectively by the antiarrhythmic agent E-4031. This allows new approaches in cancer therapy.

20

The antiarrhythmic agent E-4031 is a 4-[1-[2-(6-methyl-2-pyridinyl)ethyl-4-piperidin-yl]carbonyl]methanesulfoanilide · 2HCl of the following formula:



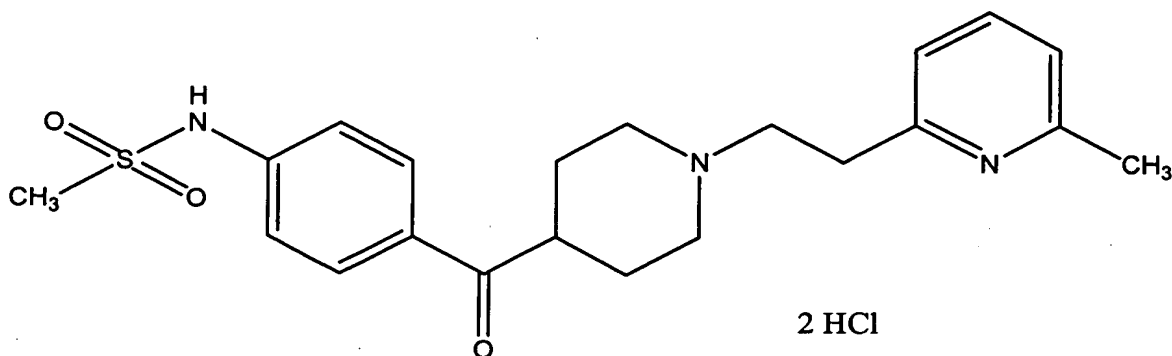

25

This invention is based on the following tests and measures.

Patients

5 Tests were performed on 24 tissue biopsies from 18 different patients (twelve women and six men between the ages of 51 and 86, average age 67.7 years) with colorectal cancer of UICC classifications I through IV. Five cancers were located in the colon, four were located in the sigmoid colon and nine were located in the rectum. The tissue biopsies were excised from the surrounding tissue to prevent
10 cross-contamination. A new scalpel was used for each individual tissue biopsy.

The clinical and histopathological UICC classification as well as the Dukes' classification of patients with colorectal adenocarcinoma yielded the following result:

15

Stage I – Duke A: 3 (pT1 = 1, pT2 = 2)

Stage III – Duke B: 5 (pT3 = 5, pT4 = 0)

Stage III – Duke C: = 7 (pN1 = 4, pN2 = 3)

Stage IV – Duke D: 3 (pM1 = 3)

20

Histopathologically negative biopsies of colon tissue of seven patients (four women and three men between the ages of 60 and 68, average age 62.8), three of which were from a tubulovillous adenoma of the colon and four of which were from a sigmoid diverticulitis were used as the negative controls (Table 2).

25

The histopathological diagnoses, UICC classification and Dukes' classification as well as the TNM classification were performed under standardized conditions. The tissue biopsy was deep-frozen in liquid nitrogen immediately after excision and stored at -80°C until RNA extraction.

30

All the cellular RNA isolation from the frozen tissue biopsy was performed using the Qiagen RNeasy mini-kit according to the manufacturer's instructions (Hilden,

Germany). The amount and purity of the RNA were determined by spectrophotometry at wavelengths of 260 nm and 280 nm.

5 The Colo-205 colorectal carcinoma cell line was used as a positive control for detecting the sensitivity of these experiments.

Reverse transcription

10 The cDNA was synthesized from 2 µg total RNA in a volume of 20 µL reaction mixture containing 4 µL of 5× reaction buffer (50 mmol/L Tris-HCl, pH 8.3, 75 mmol/L KCl and 3 mmol/L MgCl₂), 500 µmol/L dNTP, 100 µmol/L solution of poly-dT15 primer (Roche Diagnostic, Mannheim, Germany) and 500 units of Superscript II (Gibco BRL, Gaithersburg, MD, USA). The mixture was incubated for 60 minutes at 42°C, then heated for two minutes at 90°C and next cooled on ice.

15

Primer sequences for the RT-PCR analysis:

The following primer sequences were used for the subsequent RT-PCR tests:

20 The primer sequences for CEA mRNA were:

- A, 5'-TCTGGAAGTTCTCCTGGTTCTCTCAGCTGG-3' for the outer sense;
- B, 5'-TGTAGCTGTTGCAAATGCTTTAAGGAAGAA-3' for the antisense; and
- C, 5'-GGGCCACTGTCGGCATCATGATTGG-3' for the inner sense cases.

25 The primer sequences for CK-19 mRNA were:

- A, 5'-GTGGAGGTGGATTCCGCTCC-3' for the outer sense;
- B, 5'-TGGCAATCTCCTGCTCCAG-3' for the outer antisense;
- C, 5'-ATGGCCGAGCAGAACCGGAA-3' for the inner sense; and
- D, 5'-CCATGAGCCGCTGGTACTCC-3' for the inner antisense cases.

30

The primer sequences for CK-20 mRNA were:

- A, 5'-GCGTTTATGGGGGTGCTGGAG-3' for the outer sense;

B, 5'-AAGGCTCTGGGAGGTGCGTCTC-3' for the outer antisense;
C, 5'-CGGCGGGGACCTGTTTGT-3' for the inner sense; and
D, 5'-CAGTGTTGCCAGATGCTTGTG-3' for the inner antisense cases.

5 The primer sequences for the HERG mRNA were:

A, primer up 5'-AGCTGATCGGGCTGCTGAAGACTG -3' and

B, primer down 5'-AATGAGCATGACGCAGATGGAGAAG-3'.

To investigate the integrity of the extracted RNA and to ensure that equimolar RNA
10 was used, the extracted RNA was tested with glyceraldehyde-3-phosphate
dehydrogenase (GAPDH) by RT-PCR. The primary sequences for GAPDH were:
5'-CCACCCATGGCAAATTCCATGGCA-3' sense and
5'-TCTAGACGGCAGGTCAGGTCCACC-3' antisense primers.

15 **Reverse transcriptase polymerase chain reaction (RT-PCR):**

Two-step RT-PCR was used for amplification of cDNA of CEA, CK-19 and CK-20
as well as HERG.

20 PCR was performed as follows: PCR was performed in a volume of 50 μ L and 2 μ g
of the total RNA per sample. For the first PCR round, 2 μ L aliquots of the cDNA
solution were mixed with 10.5 μ L of the PCR reaction mixture containing 1.25 μ L
10 \times PCR buffer (10 mmol/L Tris-HCl, pH 8.3, 50 mmol/L KCl and 1.5 mmol/L
MgCl₂), 200 μ mol/L dNTP, 0.5 μ mol/L of each primer and 2.5 units of platinum Taq
25 polymerase (Gibco BRL, Gaithersburg, MD).

The reaction was continued in a PCR Thermocycler (Biometra, Göttingen,
Germany). For CEA, CK-19 and CK-20 amplification, the following conditions were
used: activation of Taq polymerase for four minutes at 95°C, template denaturing
30 for 45 seconds at 95°C, annealing for 45 seconds at 60°C and elongation for
45 seconds at 72°C for 20 cycles. HERG amplification was performed for
four minutes at 95°C, for one minute at 55°C, for one minute at 72°C and for one

minute at 95°C for 30 cycles. Two microliters of the first PCR product were transferred to a second tube and amplified further (CEA, CK-19 and CK-20: for four minutes at 95°C; 45 sec at 95°C; 45 sec at 60°C and 45 sec at 72° in 20 cycles and HERG for four minutes at 95°C; one minute at 55°C; one minute at 72°C and one minute at 95°C in 30 cycles). All pipetting work was performed on ice while working at a sterile workbench and then the tubes were placed in the Thermocycler. First however, they were heated to the denaturing temperature before amplification was started.

The amplified DNA fragments were 132 base pairs (bp) for CEA primer pairs, 328 base pairs for CK-19 primer pairs, 485 base pairs for CD-20 primer pairs and 386 base pairs for HERG primer pairs. Each tissue biopsy was tested at least twice.

To check on the integrity for cDNA, amplification for GAPDH was performed in 25 cycles with 603 base pairs of the cDNA fragments (four minutes at 95°C; 45 sec at 95°C; 45 sec at 60°C; and 45 sec at 72°C).

The PCR products were applied to a 2% agarose gel and stained with ethidium bromide.

Sensitivity tests of the RT-PCR method

The Colo-205 colorectal cancer cell line was used as a positive control for the detection sensitivity in these experiments. To determine the sensitivity of the method, dilution series of 10^6 to 10^0 colorectal carcinoma cells (Colo-205) were prepared and then 10^7 lymphocytes from healthy donors were added. RT-PCR was performed after extraction of the total RNA. The dilution series of the RNA showed that the primers were capable of detecting a quantity of mRNA equivalent to one tumor cell in 10^6 lymphocytes.

Immunohistochemistry

Biopsies of colorectal carcinomas and healthy colorectal tissue were fixed in buffered formalin and embedded in paraffin. The histology was evaluated on sections stained with hematoxylin and eosin. Additional sections were used for the immunohistochemical verification.

For the immunohistochemistry of the anti-HERG antibody, a protocol of the ABC (avidin-biotin-peroxidase complex) detection method was used.

After applying the sections to microscope slides and air drying them overnight at 37°C, deparaffinization was performed with xylene and rehydration was performed with a descending alcohol series. The endogenous peroxidase was blocked by immersion of the sections for ten minutes in a solution of 19 mL phosphate buffer, 1 mL methanol and 200 µL 30% H₂O₂. Then the sections were rinsed with PBS 6× 10 min.

To reduce the nonspecific antibody binding, the sections were preincubated with normal goat serum.

Then the sections were incubated for one hour at 4°C with rabbit anti-ERG1 (HERG) (AB5222-200UL, Chemicon, Temecula, CA, USA) as the primary antibody in a 1:500 dilution. After rinsing three times with PBS, the sections were incubated in biotinylated anti-rabbit antibody (Vector) in a dilution of 1:200 for one hour at 25°C. Then the sections were rinsed three times with PBS. Next they were incubated with the ABC complex (Vector) for one hour at 25°C. After rinsing several times, the sections were treated with 3,3'-diaminobenzidine tetrahydrochloride (DAB) (Sigma) for three minutes at 25°C according to a standard protocol (0.05% DAB in 0.1M phosphate buffer and 0.3% H₂O₂) for visualization of the primary antibody.

The staining of the sections was compared under a microscope. The staining reaction was stopped by rinsing with PBS.

5 When a positive antibody reaction was obtained, the affected tissue area was stained brown homogenously.

After immunohistochemistry, the sections were dried overnight, dehydrated and then covered.

10 Negative controls: same procedure without primary antibody.

Positive controls: experiments with anti-ERG1 (HERG) antibody were performed on sections of human heart.

15 **Proliferation test on the Colo-205 colorectal carcinoma cell line with E-4031**

Proliferation tests (growth experiments) were performed with the 3-(4,5-dimethylthiazol-2-yl)-2,5-diphenyl-2H-tetrazolium bromide MTT test. Cells of the Colo-205 colorectal carcinoma cell line were harvested with 0.05% EDTA and then
20 counted. The cells were then sown in a 96-well plate with 10^4 live cells per well and left for 24 hours to adhere. After 24 hours, the medium was exchanged with E-4031 in various concentrations of 1 μ m, 5 μ M and 10 μ M. The final volume was 200 μ L per well. After incubating for 0 to 7 days, 20 μ L MTT (5 mg/mL in PBS) was added and incubated for two hours at 37°C. The medium was then removed and
25 100 μ L dimethyl sulfoxide (Sigma, Germany) was placed in each well for ten minutes.

A 96-well microtiter plate reader (Comtek, Germany) was used for the analysis. At a wavelength of 570 nm angstrom the MTT test was read in the ELISA microtiter
30 plate reader. The average concentration in a set of five wells was measured.

The absorption of the untreated controls was assumed to be 100% and the IC₅₀ was calculated accordingly.

Statistical analysis

5

A difference of $P < 0.05$ was assumed to be significant.

Results of RT-PCR

10 CEA, CK-19 and CK-20 were expressed in the carcinoma, in the control tissue and in the Colo-205 colorectal cell line. HERG expression, however, was 100% limited to only the carcinoma tissue and the Colo-205 cells. As shown in Fig. 1 and Table 1, tissue biopsies which definitely show a colorectal carcinoma in the histopathological examination also showed expression of all markers (CEA, CK-19,
15 CK-20 and HERG). Colorectal tissue from patients without a malignancy would also express CEA, CK-19 and/or CK-20, but no HERG could ever be detected (Table 2). When RT-PCR was performed without the RT enzyme, no bands could be detected in the Colo-205 cell line, which proves that no DNA was present and thus the RT-PCR conditions are adjusted very well.

20

In columns 1 and 15, Fig. 1 shows 100 base pair increments as control bands. Column 2 shows the GAPDH control which was positive in all samples. The results in columns 3 through 6 are from a tissue biopsy of a patient with sigmoid diverticulitis (patient no. 6 in Table 2) and the results in columns 7 through 10 were
25 obtained on a tissue biopsy of a patient with a tubulovillous adenoma of the colon (patient no. 1 in Table 2). The bands in columns 11 through 14 represent a tissue biopsy of patient with a colorectal carcinoma (patient no. 3 in Table 1). The DNA fragments are applied to a 2% agarose gel and stained with ethidium bromide.

30 As summarized in Table 1, CEA can be detected in 22 (91.7%) tissue biopsies of colorectal carcinomas (of 18 different patients tested), CK-19 can be detected in

19 tissue biopsies (79.2%), CK-20 in 23 tissue biopsies (95.8%) and HERG alone can be detected in 100%, i.e., all 24 tissue biopsies.

5 In all samples, except for CK-19 and CD-20 expression in patient no. 2, there were no differences in the mRNA results of the various tissue biopsies from the same test preparation (patients nos. 4, 6, 7, 8, 9) (Table 1).

Table 1. Detection of mRNA expression of tumor markers CEA, CK-19, CK-20 and HERG by RT-PCR in colorectal carcinomas

Patient	GAPD H	CEA	CK-19	CD-20	HER G	Staging TNM	Localization
1	pos	pos	pos	pos	pos	III- T4, N1 (2/10), M0	Sigmoid
2a	pos	pos	neg	pos	pos	III-T3, N1 (1/9), M0	Colon
2b	pos	pos	pos	pos	pos		
3	pos	pos	neg	pos	pos	II- T3, N0 (0.15), M0	Colon
4a	pos	pos	pos	pos	pos	IV- T3, N2 (25/27), M1	Rectum
4b	pos	pos	pos	pos	pos		
5	pos	neg	pos	pos	pos	III- T2, N1 (2/12), M0	Sigmoid
6a	pos	pos	pos	pos	pos	III- T3, N1 (1/35), M0	Rectum
6b	pos	pos	pos	pos	pos		
7a	pos	pos	neg	pos	pos	III- T3, N2 (21/27), M0	Rectum
7b	pos	pos	neg	pos	pos		
8a	pos	pos	pos	pos	pos	I- T2, N0 (0/10), M0	Colon
8b	pos	pos	pos	pos	pos		
9a	pos	pos	pos	pos	pos	II- T3, N0 (0.4), M0	Rectum
9b	pos	pos	pos	pos	pos		
10	pos	pos	pos	pos	pos	IV- T3, N2 (6/16), M1	Rectum
11	pos	pos	pos	pos	pos	II- T3, N0 (0/4), M0	Colon
12	pos	pos	pos	pos	pos	IV- T3, N2 (6/16), M1	Sigmoid
13	pos	pos	pos	pos	pos	II- T3, N0 (0/7), M0	Rectum
14	pos	pos	pos	pos	pos	II- T3, N0 (0/13), M0	Colon
15	pos	pos	pos	pos	pos	III- T3, N2 (6/11), M0	Rectum

16	pos	pos	pos	pos	pos	I- T1, N0 (0/16), M0	Sigmoid
17	pos	pos	pos	pos	pos	III- T3, N2 (6/36), M0	Rectum
18	pos	neg	neg	pos	pos	II- T3, N0 (0/16), M0	Rectum

The grading (degree of histopathological differentiation) of the colorectal carcinomas was G2 for all tissue biopsies except the biopsy from patient no. 1 (G2-3), patient no. 4 (G3) and patient no. 9 (G2-3).

HERG mRNA was not detected in any (0%) of the histopathologically negative colorectal tissue biopsies of three patients with a tubulovillous adenoma of the colon and the four patients with sigmoid diverticulitis who served as negative controls (Fig. 1 and Table 2).

The mRNA of the tumor markers CEA, CK-19 and CK-20 was positive in all patients with an adenoma of the colon (100%). The mRNA of the markers CEA, CK-19 and CK-20 was positive in two patients (50%) in the tissue biopsies of the patients with sigmoid diverticulitis.

Table 2. Detection of mRNA expression of tumor markers CEA, CK-19, CK-20 and HERG by RT-PCR in histopathologically negative colorectal tissue.

Patient	GAPDH	CEA	CK-19	CK-20	HERG	Histology	Localization
1	pos	Pos	pos	pos	neg	tubulovillous adenoma	Colon
2	pos	Pos	pos	pos	neg	tubulovillous adenoma	Colon
3	pos	Pos	pos	pos	neg	tubulovillous adenoma	Colon
4	pos	Pos	neg	neg	neg	sigmoid diverticulitis	Sigmoid
5	pos	Pos	pos	pos	neg	sigmoid diverticulitis	Sigmoid
6	pos	Neg	pos	pos	neg	sigmoid diverticulitis	Sigmoid
7	pos	Neg	neg	neg	neg	sigmoid diverticulitis	Sigmoid

Results of immunohistochemistry

Results of immunohistochemical detection of the anti-ERG1 (HERG) antibody definitely show an immunohistochemically positive reaction by staining of the malignant (glandular) tissue components in question in all biopsies of the colorectal carcinoma (Table 3). The immune reactivity is limited to the basal part of the cytoplasm of the epithelial cells (Figs. 3 and 4). In addition to epithelial cells, diffuse reactions can also be detected in the lamina propria and in the blood vessels (blood cells). In addition, isolated cells not characterized further are found in the muscle layers.

The remaining intestinal sections of the resected material from the same tumor patient that were histopathologically negative were also immunohistochemically negative in most tissue biopsies. However, in isolated cases of immunohistochemically positive tissue biopsies, a weak but definitely positive immune reaction was found in the basal epithelial cells at the base of the glands in the remaining sections of the resected intestine that were histopathologically negative (Fig. 6). In a representative number of patients, a locoregional recurrence of the carcinoma was detected within a period of two years after surgical resection of the colorectal carcinoma (patients nos. 19-25 in Table 3).

This sensitive and reliable immunohistochemical detection of HERG in histopathologically unremarkable tissue and thus the detection of micrometastases make HERG a reliable tumor marker.

In no case did the histopathologically negative colorectal tissue biopsies of benign intestinal changes (sigmoid diverticulitis, colorectal adenomas) or healthy colorectal tissue biopsies (regular healthy intestinal mucosa) show staining in any cases and thus they gave a negative immunohistochemical reaction (Table 4 and Fig. 5).

Table 3. Immunohistochemical results in the colorectal carcinoma tissue and in the histopathologically negative remaining colorectal tissue of the same tumor patient (of patients with continuous numbers 1 through 25, patients nos. 1 through 18 are included in PCR).

Patient	Carcinoma tissue	Remaining intestine of the resected tissue histologically negative
1-18	Positive	Negative
19-25	Positive	Positive

5

Table 4: Immunohistochemical results in histopathologically negative tissue biopsies (of the patients with continuous nos. 1 through 25, patients nos. 1 through 7 of PCR are included).

Patient	Regular healthy intestinal mucosa
1-6	Negative
	Sigmoid diverticulitis
7-18	Negative
	Colorectal adenoma
19-25	Negative

10

Results of the proliferation assay

Fig. 2 shows the inhibition of proliferation of the Colo-205 colorectal carcinoma cell line by the selective inhibitor E-4031 of the HERG potassium channel.

15

E-4031 was supplied to the cells in three different concentrations (1, 5 and 10 μ M) and then the growth response of the colorectal carcinoma cells was measured on the five following days. Growth of the carcinoma cells was inhibited by the concentrations of E-4031, due to the blocking of the HERG potassium channel, which is important for the growth of cancer, and then the cancer cells died off.

20

Thus according to the present invention, a tumor marker has been discovered which makes it possible to reliably differentiate cancerous (malignant) tissue from

non-cancerous (benign) colorectal tissue and thus to detect cancer and also detect cancerous tumor cells in histopathologically unremarkable tissue. In colorectal adenomas, this is especially important for reliable early detection of carcinoma cells and for reliable detection of micrometastases in histopathologically unremarkable tissue, and in the lymph nodes it is important for the course of treatment and for the prognosis.

CEA is not suitable as such a marker because CEA mRNA has not been detected in stage I colorectal carcinomas but it is expressed in all tissue biopsies of tubulovillous colon adenomas and in two samples of sigmoid diverticulitis which functioned as negative controls. It is consistent with the findings presented here that Bhatnagar et al. found (by means of quantitative enzyme immunoassay and immunocytochemistry) that CEA is not present at all in moderately to slightly differentiated colorectal tumors. Boucher et al. demonstrated that CEA occurs not only in adenocarcinoma of the colon but also in healthy adjacent mucosal tissue of the colon.

CK-19 and CK-20 occur not only in serum but only in colorectal tissue so they are not reliable tumor markers. They cannot be detected in advanced stage III carcinoma, but they can be detected in some control tissue biopsies. This confirms previous observations that CK-19 and CK-20 can also be discovered in healthy intestinal mucosa but are not present in some tumors. The observation that the abundant occurrence of CK-19 in well-differentiated tumor tissue and in low-grade dysplasia with slight cellular proliferation as well as the low occurrence in slightly differentiated carcinoma tissue and in high-grade dysplasia with a high proliferation rate as well as the slight expression of CK-20 in colorectal carcinoma in comparison with healthy colon tissue all suggest that the negative tumor biopsies of stage III is in a high proliferation status. The contrary findings of the tissue biopsy from patient no. 2 (Table 1) additionally show that the markers are not distributed uniformly in the tumor.

In contrast with the findings for CEA, CK-19 and CK-20, HERG expression was found selectively in all colorectal carcinomas regardless of the tumor stage and was negative in all control tissue biopsies. This can be detected on a molecular biological level by detection of HERG RNA using the PCR method as well as by immunohistochemistry by detection of the HERG protein selectively in the colorectal carcinoma cells.

HERG-positive reactions were detected by immunohistochemical methods in some tumor patients. In some histopathologically negative residual intestinal components of resected tissue from tumor patients, In the two years following surgical resection of the carcinoma, these patients experienced a locoregional recurrence of the colorectal carcinoma. This is a sign of micrometastases in histopathologically unremarkable colorectal tissue.

By detection of HERG with two sensitive independent methods, both of which are conventional, there is an enormous gain in the quality and reliability of detection results.

Therefore, the HERG potassium channel is a highly selective tumor marker for colorectal tissue.

It is also a valuable marker for other epithelial carcinomas because it also occurs in endometrial cancer. The data presented suggests a strong involvement of the EAG potassium channels, including the HERG potassium channel, which has recently been suspected on the basis of *in vitro* studies, in the carcinogenesis. These potassium channels have been found in various tumor cell lines which transfer a transformed phenotype into transfected cells of mammals and favor tumor progression in immunosuppressed mice. Since the HERG potassium channel is of immense important for tumor growth and/or survival of the tumor, proliferation studies have shown that by selective blockade of the HERG potassium channel by E-4031, the carcinoma cells are induced to die off. The HERG potassium channel as a functional tumor marker for colorectal carcinoma is

thus not only a selective tumor marker but also permits a new approach for cancer therapy through selective inhibition of E-4031.

5 The surprising and valuable findings of this invention can be summarized by stating that a reliable diagnosis of colorectal carcinoma cells is possible by selective HERG gene expression in two independent test methods (immunohistochemistry and PCR) with a novel and highly selective marker being used in the form of the HERG potassium channel, and the growth of tumor cells being inhibited by the antiarrhythmic agent E-4031.